SVOA Orthopaedics ISSN: 2752-9576



Case Report 🔒

# Insights into the Management of Lateral Meniscus Tears with Concomitant ACL Injuries: A Case-Based Approach

Abdullah Elabdullah MD\*

#### Abstract

The objective of this case study is to explore the pathology of lateral meniscus injuries associated with anterior cruciate ligament (ACL) injuries. The discussion delves into the prevalence and types of meniscal injuries, with a particular focus on lateral meniscal tear patterns in ACL-deficient knees. Additionally, it examines surgical techniques employed for meniscal repair and their integration with ACL reconstruction (ACLR), as well as the impact of these interventions on clinical outcomes, including joint biomechanics, stability, and long-term preservation of knee function.

Keywords: ACL Injuries; Osteoarthritis; Lateral Meniscus Tears.

## Introduction

The ACL is a key stabilizer that limits anterior tibial translation and rotational instability of the knee [1]. It consists of two functional bundles—the anteromedial and posterolateral—that work synergistically across the range of motion to stabilize the joint. When the ACL is injured, the loss of this primary restraint leads to increased anterior-posterior translation, rotational instability, and altered joint kinematics. These changes predispose the knee to secondary injuries, including meniscal tears and chondral damage, and accelerate degenerative processes such as osteoarthritis [2].

The menisci—crescent-shaped fibrocartilaginous structures—serve as secondary stabilizers of the knee by distributing axial loads, absorbing shock, and enhancing joint congruity. The medial meniscus primarily functions as a restraint against anterior tibial translation, helping to limit excessive forward movement of the tibia, particularly in ACL-deficient knees. This role is essential in maintaining joint stability and preventing further damage[3]. The lateral meniscus, on the other hand, plays a crucial role in stabilizing the knee, mainly by resisting internal rotation and to a slight degree by limiting anterior tibial translation. This function is especially evident in ACL-deficient knees, where the lateral meniscus helps control instability during movements like the pivot-shift test. The posterior root of the lateral meniscus is particularly important in limiting internal rotation at higher flexion angles. When this root is torn, knee translation and rotation increase significantly, leading to a more pronounced pivot shift and greater instability in ACL-deficient knees [4].

These biomechanical disturbances underscore the critical importance of addressing both ACL and meniscal injuries in a coordinated manner. Surgical interventions, such as ACL reconstruction (ACLR) combined with meniscal repair, aim to restore the knee's native biomechanics by reestablishing ligamentous and meniscal integrity. Preserving or repairing the meniscus during ACLR is essential, as its removal or loss of function can exacerbate joint instability, impair shock absorption, and accelerate osteoarthritic changes [5,6,7,8].

This case-based discussion explores the intricate biomechanical relationship between the ACL and the lateral meniscus, emphasizing the importance of recognizing and addressing concomitant injuries. It highlights their critical role in restoring joint stability, optimizing surgical and functional outcomes, and preserving knee function over the long term.

Published: March 14, 2025

Citation: Elabdullah A. Insights into the Management of Lateral Meniscus Tears with Concomitant ACL Injuries: A Case-Based Approach. SVOA Orthopaedics 2025, 5:2, 30-37. doi: 10.58624/SVOAOR.2025.05.005

Consultant in orthopedics and trauma surgery, MVZ Westheim, Germany.

<sup>\*</sup>Corresponding Author: Abdullah Elabdullah, MD, Consultant in orthopedics and trauma surgery, MVZ Westheim, Germany.

https://doi.org/10.58624/SVOAOR.2025.05.005

Received: December 23, 2024

# **Clinical Presentation and Initial Assessment**

A 29-year-old female competitive handball player sustained a knee injury while landing from a jump with a twisting rotation on her right knee. She has a history of ACL reconstruction (ACLR) on the same knee 4 years ago. She has no significant medical history, takes no medications, and has no history of other surgeries.

She initially presented to the emergency room with:

Effusion and swelling over the anterolateral right knee. Restricted range of motion (ROM): 0-10-80°. Moderate pain. Clinical tests: Varus-Valgus test stable without laxity. Lachman test positive (Grade II). Pivot shift test Grade II. Steinmann test positive laterally. McMurray shows pain but no snapping or palpable click. Tegner Lysholm 50.

#### Imaging:

X-rays ruled out fractures. Tibial and femoral canal widening after ACLR, correct positioning of the end-button.

The patient was initially treated with a knee brace and crutches, NSAIDs, and physiotherapy.

MRI revealed a ruptured ACL graft and a radial tear of the posterior horn of the lateral meniscus (Fig. 1).

#### First stage Operation (4 weeks post-injury)

Knee arthroscopy confirmed a lateral meniscus tear classified as LMORT (Type 3) with injury to the ACL graft. (Fig. 2) The

procedure included:

- Meniscus repair: using two all-inside meniscus repair systems, one in the middle third (red-white zone) and one in the inner third (white-white zone), to preserve meniscal function and restore hoop stresses. (Fig. 3)

-ACL graft debridement: Thorough inspection of the notch revealed remnants of the previous ACL graft. Remaining ACL tissue was carefully debrided using a motorized shaver, exposing the lateral notch wall and tibial footprint. Tunnel positions and sizes on both the femur and tibia were assessed, confirming significant tunnel widening as the primary indication for a two-stage revision.

- Infection exclusion: Synovial and ACL tissue biopsies were taken for culture to exclude infection, which was subsequently ruled out.

- Tunnel preparation: Femoral and tibial tunnels were debrided to healthy, bleeding cancellous bone using shavers, curettes, and angled instruments. Bone grafting was performed to restore tunnel integrity and prepare for the second-stage ACL reconstruction.

#### **Rehabilitation protocol**

- Hinged knee brace set at 0-0-60° for four weeks, followed by 0-0-90° for two weeks.- PRICE and cryotherapy: 5–7 times per day with compression.

- Partial weight-bearing (20 kg) using crutches, then progress to full weight-bearing by weeks 6-8 with brace support.

- Rehabilitation with light active ROM exercises: Heel slides, straight leg raises, quadriceps activation, patellar mobilizations, proximal hip strengthening, and gait training with crutches. Active-assisted flexion/extension, wall slides, hamstring isometric exercises, squats, step-ups and step-downs, resistance band exercises for quads, hamstrings, and glutes, single-leg balance training, and lateral movements. Progressive strengthening of hamstrings and quadriceps.

#### Follow-Up (12 weeks post-stage 1):

Symptoms: No pain or effusion reported. Feeling of giving way.

ROM: Improved to extension/flexion 0-0-110°.

Lachman test (Grade II), Pivot shift test: Positive Grade I, indicating residual rotational instability.

Steinmann test: Negative.

#### Second stage surgery (Approximately 4 Months Post-First Stage)

ACL reconstruction using a tripled semitendinosus graft. Fixation: Femoral fixation with ACL TightRope with end-button and tibial fixation with TightRope with a suture button.

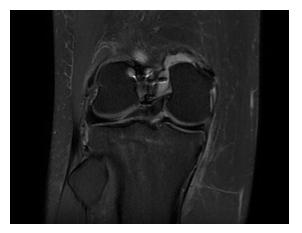

Fig 1: MRI shows a radial tear of the posterior horn of the lateral meniscus.

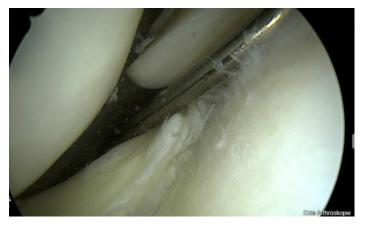

Fig 2. Radial tear of the posterior horn of the lateral meniscus LMORT Type 3.

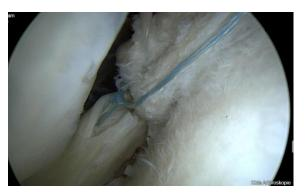

Fig 3. Refixation of the tear was performed using two all-inside repairs: one in the middle third (red -white zone) and one in the inner third (white-white zone). The image shows only the suture in the inner third.

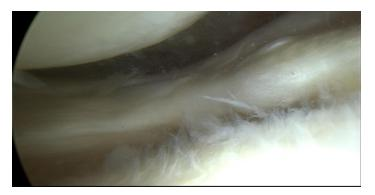

Fig 4. The tear on the posterior root of the lateral meniscus shows significant healing approximately 4 months after the Refixation.

The intraoperative findings revealed a healed tear on the posterior horn of the lateral meniscus with restored tissue continuity, stability, and no signs of re-tearing. A small amount of mature scar tissue was observed, indicating normal fibrous remodeling and integration with the surrounding meniscus. The repaired segment was firmly anchored, with no displacement or instability upon probing, and the meniscus demonstrated full structural and functional recovery (Fig. 4).

#### **Postoperative protocol:**

- PRICE with cryotherapy: 5–7 times per day with compression.
- Progressive full weight-bearing allowed, but no flexion with weight-bearing.
- Hinged knee brace ROM 0-120°.

- Physical therapy focused on extension and active quadriceps strengthening: Heel slides, passive knee extension (towel under ankle), patellar mobilizations, straight leg raises, wall slides, stationary cycling, seated assisted knee flexion, passive terminal extension ( $40^{\circ}-0^{\circ}$ ) with heel prop, quadriceps re-education (E-stim/biofeedback), hamstring progressive resistance exercises, and ROM/stretching of all muscle groups.

#### Outcome

12-month follow-up after the second stage: ROM maintained at 0-0-130°. Discomfort with deep squats, no catching or locking sensation.

*Clinical tests:* Steinmann test negative. Lachman test negative (Grade I) with a firm endpoint. Pivot shift test negative (Grade 0). Single-leg stand stable. The patient has achieved good physical recovery, evidenced by a Lysholm score of 90, but has not returned to playing handball due to a combination of fear of reinjury and loss of motivation, highlighting psychological barriers as significant factors in her decision.

## Discussion

#### Epidemiology

ACL injuries are the most common knee ligament injuries, with approximately 68.6 cases per 100,000 individuals annually in the United States [9]. Concomitant meniscal injuries are highly prevalent in ACL ruptures. Swedish National ACL Register: Involving nearly 18,000 ACLR cases, this study found that 53.9% of patients had intra-articular injuries. Medial meniscus tears were identified in 25.2%, while lateral meniscus tears were noted in 21.4% [10]. In The Norwegian Knee Ligament Registry: The study identified meniscal tears in 48.5% of primary ACLRs, with 30.6% involving the medial meniscus and 24.1% involving the lateral meniscus [11]. Slauterbeck et al. demonstrated a higher percentage of injury to the lateral meniscus (52%) in comparison to medial meniscus (22%) [12]

In paediatric populations, meniscal injuries are observed in 58% of cases undergoing ACLR. Age and BMI are considered independent risk factors [13]. Moreover, individuals aged over 30 years exhibit a higher incidence of concurrent ACL and medial meniscus injuries, along with reduced repairability of these tears [14].

Acute ACL injuries often involve lateral meniscus tears, whereas medial meniscus tears are predominantly associated with chronic ACL deficiency [15]. Hagmeijer et al. observed that ACLRs performed within six months of injury resulted in a significantly lower incidence of meniscal injuries (7%) compared to delayed surgical intervention (33%) or nonoperative management (19%) [16].

#### **Biomechanics and Meniscal Contributions**

The ACL is vital for stabilising anterior-posterior and rotational knee motion [1], while the menisci act as secondary stabilisers. The medial meniscus limits anterior tibial displacement, whereas the lateral meniscus resists rotational stress during pivoting movements [3,17].

In the absence of ACL function, the medial meniscus provides resistance to anterior-posterior translation of the femoral condyle. Lateral meniscus removal causes less anterior laxity compared to medial meniscus removal [18].

ACL deficiency disturbs normal kinematics, resulting in abnormal joint loading and increased susceptibility to meniscal injuries [19-22]. Sanders et al. found that Nonoperative management or delayed ACLR significantly raises the risk of secondary meniscal tears and accelerates the development of osteoarthritis, often culminating in total knee arthroplasty [22].

#### **Tear Types and Patterns in Meniscus Injury**

Meniscal tear patterns vary significantly in ACL injury cases compared to isolated meniscal injuries [23]. The common tear types include:

- Simple Tears
- Radial Tears
- Meniscal Root Tears
- Ramp Lesions

Lateral meniscus tears are notably more prevalent in acute ACL injuries [24,25,26]. The lateral meniscus oblique radial tear of the posterior horn (LMORT) is identified in 12–15% of cases as most common in the setting of ACL tear [24,27,28]. Krych et al. classified LMORT into four types:

Type 1: Partial-thickness radial oblique tear (<10 mm from the posterior root attachment).

Type 2: Full-thickness radial oblique tear (<10 mm from the root, without root involvement).

Type 3 : Incomplete radial oblique tear ( $\geq$ 10 mm from the root, extending toward the posterior rim without root involvement).

Type 4 : Complete radial oblique tear (≥10 mm from the root, extending to the meniscofemoral ligament).

Advanced LMORT lesions (Types 3 and 4) are linked to increased anterior laxity and meniscal extrusion, underscoring the importance of surgical intervention during ACLR [29]. Similarly, lateral meniscus posterior root tears (LMPRT) are found in 14% of ACL injury cases [26] and are associated with heightened rotational instability.

#### **Clinical Outcomes and Meniscus Repair Techniques**

Historically, meniscal tears were treated with meniscectomy, which led to adverse outcomes, including osteoarthritis and increased joint instability [5,6,7]. Meniscectomy can also significantly worsen anterior translation, pivot shift, and meniscal extrusion [29].

Recent advancements highlight the critical role of meniscus repair during ACLR. Surgical intervention at the time of reconstruction not only restores knee biomechanics but also mitigates the risk of degenerative changes like osteoarthritis. Recognising tear patterns is essential to effective management. Meniscal repairs adhere to fundamental principles: anatomic reduction, biologic augmentation, and circumferential compression. Emerging surgical methods now enable the preservation of tissue previously deemed irreparable, offering promising clinical results.

Repairing meniscal tissue during ACLR has since shown better outcomes: While meniscus resection ultimately leads to end stage osteoarthritis, meniscus repair has shown favourable long-term joint preservation. Long-term follow-up studies indicate that meniscus repair reduces the need for subsequent surgical interventions [30,31]. Clinical outcomes such as reduced anterior laxity, restored stability, and improved joint biomechanics were observed with repairs compared to meniscectomy [32].

Also Radiological assessments indicate that combined ACLR and meniscus repair can sometimes lead to increased cartilage deterioration [33]. However, these outcomes often reflect the severity of the initial injury rather than the intervention itself.

Improvements in Lysholm and IKDC clinical outcomes scores were appreciated following LMPR repair in the setting of ACLR in the included studies [34-38].

# Conclusion

Lateral meniscus injuries are common in ACL-deficient knees and significantly impact joint stability and long-term outcomes. The lateral meniscus plays a key biomechanical role, complementing ACL function by resisting rotational and translational forces. Radial tears, particularly LMORT, are classified into four types, highlighting their complexity. Accurate diagnosis and proper fixation during ACLR are essential to restore biomechanics, improve outcomes, and protect against osteoarthritis.

# **Conflicts of Interest**

The author declare no conflicts of interest.

#### References

- 1. Domnick C, Raschke MJ, Herbort M. Biomechanics of the anterior cruciate ligament: Physiology, rupture and reconstruction techniques. World Journal of Orthopedics. 2016;7(2):82–93. https://doi.org/10.5312/wjo.v7.i2.82.
- Mihelic R, Jurdana H, Jotanovic Z, Madjarevic T, Tudor A. Long-term results of anterior cruciate ligament reconstruction: a comparison with non-operative treatment with a follow-up of 17-20 years. Int Orthop. 2011;35(7):1093–7. doi: 10.1007/s00264-011-1206-x.
- 3. Levy IM, Torzilli PA, Warren RF. The effect of medial meniscectomy on anterior-posterior motion of the knee. J Bone Joint Surg Am. 1982;64(6):883–8. Hoshino Y, Miyaji N, Nishida K, Nishizawa Y, Araki D, Kanzaki
- Frank JM, Moatshe G, Brady AW, et al. Lateral Meniscus Posterior Root and Meniscofemoral Ligaments as Stabilizing Structures in the ACL-Deficient Knee: A Biomechanical Study. Orthop Journal of Sports Medicine 2017;5:2325967117695756.
- Shelbourne KD, Gray T. Results of anterior cruciate ligament reconstruction based on meniscus and articular cartilage status at the time of surgery. Five- to fifteen-year evaluations. American Journal of Sports Medicine. 2000;28(4):446– 52. https://doi.org/10.1177/0363546500 02800 40201.

- Shelbourne KD, Dersam MD. Comparison of partial meniscectomy versus meniscus repair for bucket-handle lateral meniscus tears in anterior cruciate ligament reconstructed knees. Arthroscopy. 2004;20(6):581–5. https:// doi. org/ 10. 1016/j. arthro. 2004.03. 009.
- Cohen M, Amaro JT, Ejnisman B, Carvalho RT, Nakano KK, Peccin MS, et al. Anterior cruciate ligament reconstruction after 10 to 15 years: association between meniscectomy and osteoarthrosis. Arthroscopy. 2007;23(6):629–34. https://doi.org/ 10. 1016/j. arthro. 2007. 03. 094.]
- Aliya G. Feroe1 · Sean C. Clark1 · Mario Hevesi · Kelechi R. Okoroha · Daniel B. F. Saris1 · Aaron J. Krych Management of Meniscus Pathology with Concomitant Anterior Cruciate Ligament Injury Current Reviews in Musculoskeletal Medicine (2024) 17:321–334 https://doi.org/10.1007/s12178-024-09906-x·
- Sanders TL, Maradit Kremers H, Bryan AJ, Larson DR, Dahm DL, Levy BA, et al. Incidence of Anterior Cruciate Ligament Tears and Reconstruction: A 21-Year Population-Based Study. Am J Sports Med. 2016;44(6):1502–7. https://doi.org/10.1177/0363546516629944.
- Ahldén M, Samuelsson K, Sernert N, Forssblad M, Karlsson J, Kartus J. The Swedish National Anterior Cruciate Ligament. Register: a report on baseline variables and outcomes of surgery for almost 18,000 patients. American Journal of Sports Medicine. 2012;40(10):2230–5. https:// doi. org/ 10. 1177/ 03635 46512 457348.\
- Granan LP, Inacio MC, Maletis GB, Funahashi TT, Engebretsen L. Intraoperative findings and procedures in culturally and geographically different patient and surgeon populations: an anterior cruciate ligament reconstruction registry comparison between Norway and the USA. Acta Orthopaedica. 2012;83(6):577–82. https://doi.org/10.3109/ 17453 674. 2012. 741451.
- Slauterbeck JR, Kousa P, Clifton BC, Naud S, Tourville TW, Johnson RJ, et al. Geographic mapping of meniscus and cartilage lesions associated with anterior cruciate ligament injuries. Journal of Bone Joint Surgery American. 2009;91(9):2094–103. https://doi.org/10.2106/jbjs.H.00888.
- 13. Perkins CA, Christino MA, Busch MT, Egger A, Murata A,Kelleman M, et al. Rates of Concomitant Meniscal Tears in Pediatric Patients With Anterior Cruciate Ligament Injuries Increase With Age and Body Mass Index. Orthopaedics Journal of Sports Med.2021;9(3):2325967120986565. https://doi.org/10.1177/2325967120986565.
- 14. Erard J, Cance N, Shatrov J, Fournier G, Gunst S, Ciolli G, et al. Delaying ACL reconstruction is associated with increased rates of medial meniscal tear. Knee Surgery Sports Traumatologie Arthroscopy. 2023;31(10):4458–66. https://doi.org/10.1007/s00167-023-07516-7.
- 15. Cipolla M, Scala A, Gianni E, Puddu G. Different patterns of meniscal tears in acute anterior cruciate ligament (ACL) ruptures and in chronic ACL-deficient knees. Classification, staging and timing of treatment. Knee Surgery Sports Traumatology Arthroscopy. 1995;3(3):130–4. https://doi.org/10.1007/bf01565470.
- Hagmeijer MH, Hevesi M, Desai VS, Sanders TL, Camp CL, Hewett TE, et al. Secondary Meniscal Tears in Patients With Anterior Cruciate Ligament Injury: Relationship Among Operative Management, Osteoarthritis, and Arthroplasty at 18-Year Mean Follow-up. American Journal of Sports Medicine. 2019;47(7):1583–90. https:// doi. org/ 10. 1177/ 03635 46519 844481.
- N, et al. The concomitant lateral meniscus injury increased the pivot shift in the anterior cruciate ligament-injured knee. Knee Surgery, Sports Traumatology, Arthroscopy. 2019;27(2):646–51. https://doi.org/10.1007/s00167-018- 5209-7.
- 18. Levy IM, Torzilli PA, Gould JD, Warren RF. The effect of lateral meniscectomy on motion of the knee. Journal of and Bone Joint Surgery American. 1989;71:401–6.
- Tomihara T, Hashimoto Y, Takahashi S, Taniuchi M, Takigami J, Tsumoto S, et al. Analyses of associated factors with concomitant meniscal injury and irreparable meniscal tear at primary anterior cruciate ligament reconstruction in young patients. Asia Pacific Journal of Sports Medicine Arthroscopy Rehabilitation Technology. 2023;32:12–7. https://doi.org/10.1016/j.asmart.2023.04.001.
- 20. Chhadia AM, Inacio MC, Maletis GB, Csintalan RP, Davis BR, Funahashi TT. Are meniscus and cartilage injuries related to time to anterior cruciate ligament reconstruction? American Journal of Sports Medicine. 2011;39(9):1894–9. https://doi.org/10.1177/0363546511410380.

- 21. Bellabarba C, Bush-Joseph CA, Bach BR Jr. Patterns of meniscal injury in the anterior cruciate-deficient knee: a review of the literature. American Journal of Orthopaedics (Belle Mead NJ). 1997;26(1):18–23.
- 22. Sanders TL, Kremers HM, Bryan AJ, Fruth KM, Larson DR, Pareek A, et al. Is Anterior Cruciate Ligament Reconstruction Effective in Preventing Secondary Meniscal Tears and Osteoarthritis? American Journal of Sports Medicine. 2016;44(7):1699–707. https://doi.org/10.1177/0363546516634325.
- Magosch A, Mouton C, Nührenbörger C, Seil R. Medial meniscus ramp and lateral meniscus posterior root lesions are present in more than a third of primary and revision ACL reconstructions. Knee Surg Sports Traumatol Arthrosc. 2021;29(9):3059–67. https:// doi. org/ 10. 1007/ s00167- 020- 06352-3.
- 24. Daniel AV, Krych AJ, Smith PA. The Lateral MeniscusOblique Radial Tear (LMORT). Current Reviews in Musculoskelet Medicine.2023;16(7):306–15. https://doi.org/10.1007/s12178-023-09835-1.
- Feucht MJ, Bigdon S, Bode G, Salzmann GM, Dovi-Akue D, Südkamp NP, et al. Associated tears of the lateral meniscus in anterior cruciate ligament injuries: risk factors for different tear patterns. Journal of Orthop Surgery Research. 2015;10:34. https:// doi. org/ 10. 1186/ s13018- 015- 0184-x.
- 26. Forkel P, Reuter S, Sprenker F, Achtnich A, Herbst E, Imhoff A, et al. Different patterns of lateral meniscus root tears in ACL injuries: application of a differentiated classification system. Knee Surgery Sports Traumatology Arthroscopy. 2015;23(1):112–8. https://doi.org/10.1007/s00167-014-3467-6.
- Krych AJ, LaPrade MD, Cook CS, Leland D, Keyt LK, Stuart MJ, et al. Lateral Meniscal Oblique Radial Tears Are Common With ACL Injury: A Classification System Based on Arthroscopic Tear Patterns in 600 Consecutive Patients. Orthopaedics Journal of Sports Medicine. 2020;8(5):2325967120921737. https://doi.org/10.1177/2325967120921737.
- 28. Jeon YS, Alsomali K, Yang SW, Lee OJ, Kang B, Wang JH. Posterior Horn Lateral Meniscal Oblique Radial Tear in Acute Anterior Cruciate Ligament Reconstruction Incidence and Outcomes After All-Inside Repair: Clinical and Second-Look Arthroscopic Evaluation. American Journal of Sports Medicine. 2022;50(14):3796–804. https://doi.org/10. 1177/03635465221126506.
- 29. Smith PA, Bezold WA, Cook CR, Krych AJ, Stuart MJ, Wijdicks CA, et al. Kinematic Analysis of Lateral Meniscal Oblique Radial Tears in Anterior Cruciate Ligament-Reconstructed Knees: Untreated Versus Repair Versus Partial Meniscectomy. American Journal of Sports Medicine. 2022;50(9):2381–9. https://doi.org/10.1177/0363546522 11021 35. Biomechanical cadaver study demonstrating clinically relevant kinematics associated with the most common lateral meniscal oblique radial tears of the posterior horn (type 3 and type 4) when managed nonoperatively versus operatively.
- Wright RW, Huston LJ, Haas AK. Ten-Year Outcomes of Second-Generation, All-Inside Meniscal Repair in the Setting of ACL Reconstruction. Journal of Bone and Joint Surgery American. 2023;105(12):908–14. https:// doi. org/ 10. 2106/ jbjs. 22. 01196.
- 31. Tagliero AJ, Desai VS, Kennedy NI, Camp CL, Stuart MJ, Levy BA, et al. Seventeen-Year Follow-up After Meniscal Repair With Concomitant Anterior Cruciate Ligament Reconstruction in a Pediatric and Adolescent Population. American Journal of Sports Medicine. 2018;46(14):3361–7. https://doi.org/10.1177/0363546518803934.
- 32. Li M, Li Z, Li Z, Jiang H, Lee S, Huang W, et al. Transtibial pull-out repair of lateral meniscus posterior root is beneficial for graft maturation after anterior cruciate ligament recon struction: a retrospective study. BMC Musculoskelet Disorders.2022;23(1):445. https://doi.org/10.1186/s12891-022-05406-6.
- Tsujii A, Yonetani Y, Kinugasa K, Matsuo T, Yoneda K, Ohori T, et al. Outcomes More Than 2 Years After Meniscal Repair for Radial/Flap Tears of the Posterior Lateral Meniscus Combined With Anterior Cruciate Ligament Reconstruction. American Journal of Sports Medicine. 2019;47(12):2888–94. https://doi.org/10.1177/0363546519 869955.
- Ahn JH, Lee YS, Yoo JC, Chang MJ, Park SJ, Pae YR (2010) Results of arthroscopic all-inside repair for lateral meniscus root tear in patients undergoing concomitant anterior cruciate ligament reconstruction. Arthroscopy Journal of Arthroscopy and Related Surgery. 26:67–75

- 35. Okazaki Y, Furumatsu T, Kamatsuki Y, Okazaki Y, Masuda S, Hiranaka T et al (2020) Transtibial pullout repair of the lateral meniscus posterior root tear combined with anterior cruciate ligament reconstruction reduces lateral meniscus extrusion: a retrospective study. Orthopaedics and Traumatology Surgery Research 106:469–473
- 36. Pan F, Hua S, Ma Z (2015) Surgical treatment of combined posterior root tears of the lateral meniscus and ACL tears. Med Science Monitor International Medical Journal Experimental Clinical Research 21:1345
- 37. Zhang Z-Z, Zhou Y-F, Luo H, Zhang H-Z, Chen Z, Jiang C et al (2020) A novel surgical technique for arthroscopic repair of type II posterior lateral meniscal root tear. Knee 27:1560–1566
- 38. Zhuo H, Pan L, Xu Y, Li J (2021) Functional, magnetic resonance imaging, and second-look arthroscopic outcomes after pullout repair for avulsion tears of the posterior lateral meniscus root. American Journal of Sports Medicine 49:450–458

**Copyright:** © 2025 All rights reserved by Elabdullah A. This is an open access article distributed under the Creative Commons Attribution License, which permits unrestricted use, distribution, and reproduction in any medium, provided the original work is properly cited.